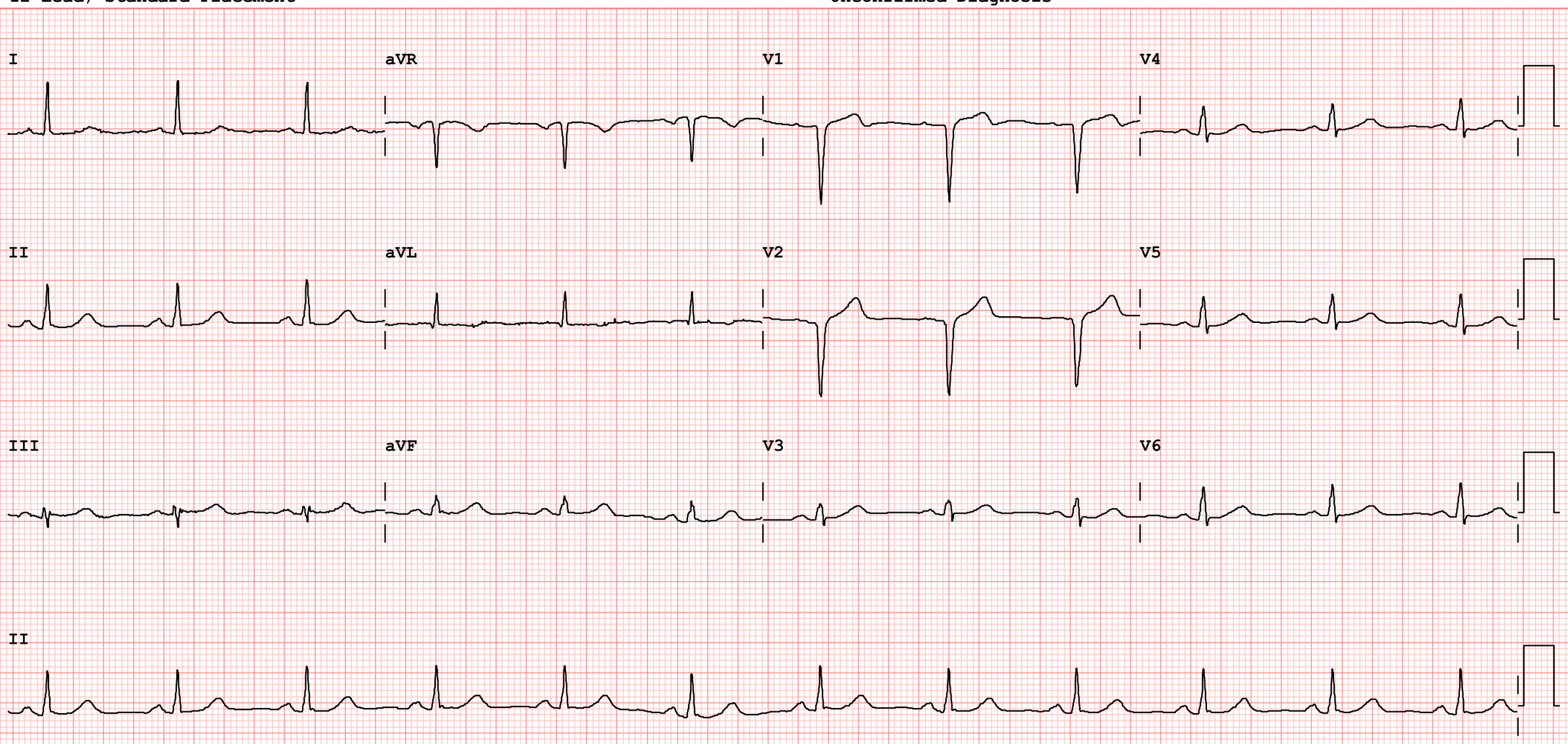
BOLUGODDU BHASKAR 21/08/2021 10:28:11

69 Years Male SRINIVASA HEART CENTRE,HNK,WGL.

Rate	70	. SINUS RHYTHM	normal P axis, V-rate 50- 99
RR	857	. ANTEROSEPTAL INFARCT, OLD	Q >40mS, V1-V2
PR	163		
QRSD	78		
QT	368		
QTcB	398		
QTcF	387		
--AXIS--			
P	59		
QRS	33		
T	67		

- ABNORMAL ECG -

12 Lead; Standard Placement Unconfirmed Diagnosis



Device: Speed: 25 mm/sec Limb: 10 mm/mV Chest: 10.0 mm/mV F 60~ 0.15-150 Hz 100B CL P?